## Surgery of the coronary arteries and valve surgery

Laszlo Lenard MD.

Coronary artery bypass surgery (CABG)

Treatment strategies for coronary artery disease

- Medical
  - Nitrate, anti-TCT, lysis, beta-blocker, ...
- Interventional
  - PCI, stent implantation, ballon dilatation, rotablator
- Surgical

 Coronary artery bypass, endarterectomy, patch, aneurism resection, plication

#### A brief history of coronary surgery

- 1876: Adam Hammer establishes that angina pain could be attributed to interruption of coronary blood supply and that heart attacks occurred when at least one coronary artery is blocked.
- 1896: Rehn: First documented heart operation –heart wound suture
- 1910: Alexis Carrell presents paper to American Surgical Association describing coronary artery bypass.
- 1928: Forssmann: first cardiac catheterization via cephalic vein on himself
- 1940's: Vineberg: direct implantation of LIMA into the myocardium
- **1953:** Dr. John *Gibbon* performed first successful open heart operation using cardiopulmonary bypass machine



*The Vineberg operation was introduced* by Dr Arthur Vineberg in the early 1940s *for revascularization of ischemic cardiac tissue with direct implantation* of the left internal mammary artery into the anterior ventricular myocardium.

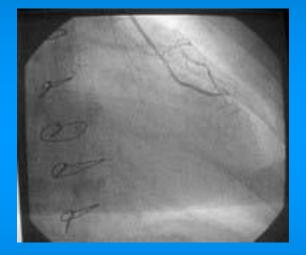

Angiography of a LIMA implanted in the muscle of the left ventricle. *Collateral circulation* between the LIMA, the *anterior interventricular and septal arteries*.

Angiography of a LIMA implanted in the muscle of the left ventricle. *Collateral circulation with the myocardial sinusoids.* 

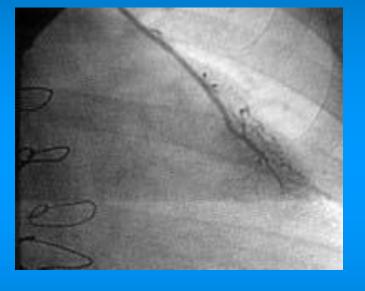

- For many years, *Vineberg* procedure was the most successful surgical therapy of angina.

- In 1956, Charles *Bailey* successfully performed the first human *coronary endarterectomy* in seven patients. By 1958, William Longmire reported successful coronary endarterectomy without cardiopulmonary bypass in 5 patients.

- Yet, *without coronary angiography* all these early attempts for surgical treatment of angina pectoris could not be well planned, and the results could not be objectively verified.

- The idea of direct operative approach to patch, or to bypass diseased coronary arteries was entertained by many cardiologists and cardiac surgeons.

- In 1910, Alexis *Carrel*, the famous pioneer of vascular anastomosis *performed aortocoronary bypass grafting in dogs*, and predicted that such an approach may have a role in the treatment of coronary artery disease in the future.

- Coronary bypass operations had to wait until coronary angiography was developed in 1958 by Frank Mason Sones, Jr..



Kolesov in the Sovietunion made the first LIMA to LAD anastomosis in 1964

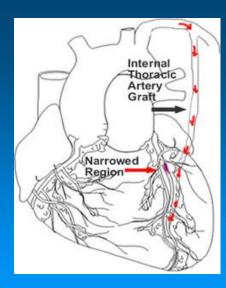

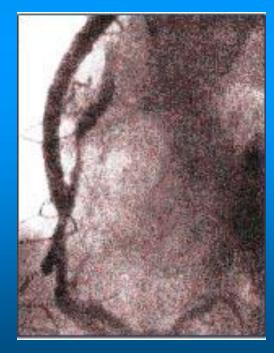

Angiogramm of Favaloro first aortocoronary bypass graft (CABG) operation performed in 1967 with SVG.

## **Milestones of coronary surgery**



René Gerónimo Favaloro (1923-2000)



Donald Effler (1915-2004)

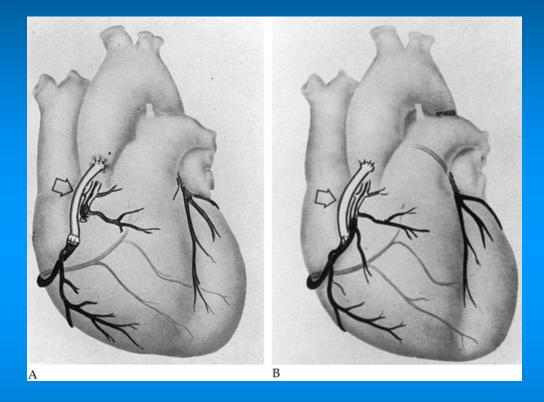

The saphenous vein bypass graft operations performed on the right coronary artery by Rene Favaloro and Donald Effler, beginning in May **1967**. (A) Aortocoronary bypass graft, end-to-end distal anastomosis. (B) Aortocoronary bypass graft, endto-side distal anastomosis.

- 1970s: Worldwide spread of CABG on CPB,
- 1990s: Modern off pump operations (OPCAB, beating heart), minimally invasive direct CAB (MIDCAB)
- 1998: totally endoscopic robot-assisted CAB (TECAB)
- **2000:** The American Heart Association reports that 350,000 U.S. patients undergo CABG each year.

## Diagnostic procedures for CABG

- Anamnesis, physical exam, laboratory findings
- ECG, ergometry
- Echocardiography
- Isotope scan
- Coronary angiography, heart catheterization
- Cardiac CT
- Cardiac MRI
- PET

## Coronary anatomy

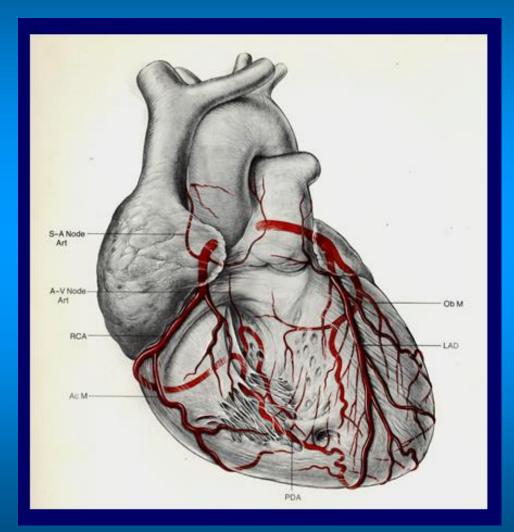

## Coronary angiogramm

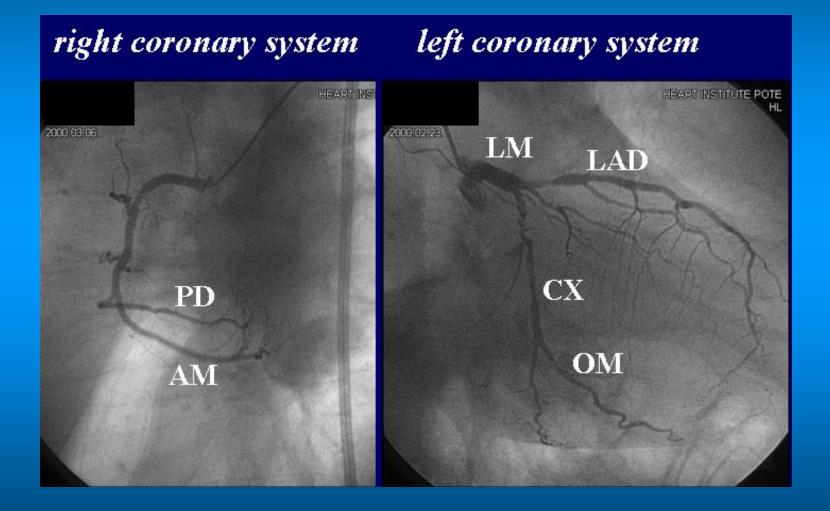

## Normal anatomy

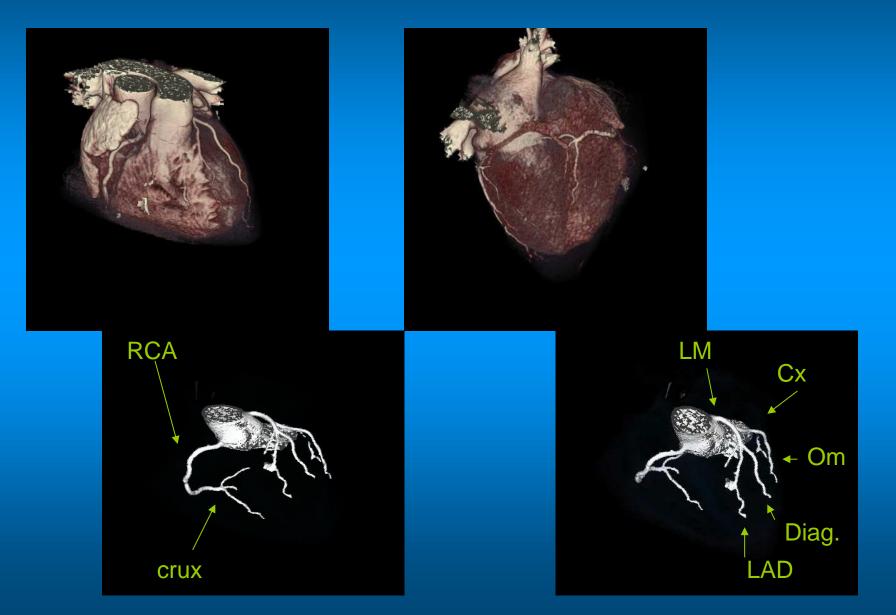

## Dominancy of coronary circulation

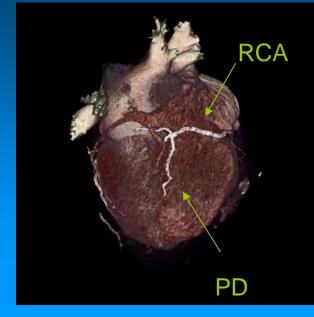

#### Right 80 - 90%

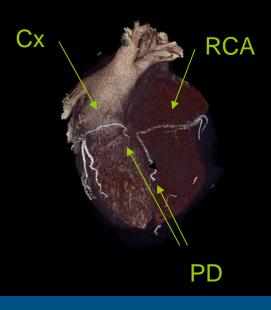

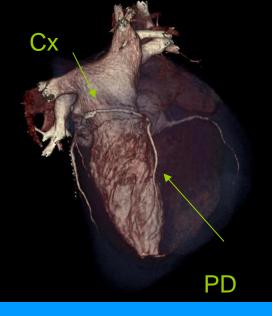

Left

Codominant

## Indications for CABG

 Significant organic coronary stenosis supplying considerable myocardium

• Viable myocardium

## Indication

- Left main stenosis
- Three vessel disease
- Two vessel disease with proximal LAD stenosis
- In-stent restenosis after PCI
- Significant stenosis: >75%, LM and prox. LAD>50%

#### Table 1. ACC/AHA Indications for Coronary Artery Bypass Grafting

	-		-	
Indication	Asymptomatic or Mild Angina	Stable Angina	Unstable Angina/ NSTEMI	Poor Left Ventricular Function
Left main stenosis >50%	Class I	Class I	Class I	Class I
Stenosis of proximal LAD and proximal circumflex >70%	Class I	Class I	Class I	Class I
3-vessel disease	Class I	Class I		Class I, with proximal LAD stenosis
2-vessel disease		Class I if there is large area of viable myocardium in high-risk area Class IIa if there is moderate viable area and ischemia	Class IIb	
With >70% proximal LAD stenosis	Class IIa	Class I with either ejection fraction < 50% or demonstrable ischemia on noninvasive testing	Class IIa	Class I
Involving proximal LAD	Class IIb			
1-vessel disease		Class I if there is large area of viable myocardium in high-risk area Class IIa, if there is viable moderate area and ischemia	Class IIb	
With >70% proximal LAD stenosis	Class IIa	Class IIa	Class IIa	
Involving proximal LAD	Class IIb			

ACC = American College of Cardiology; AHA = American Heart Association; LAD = left anterior descending (artery); NSTEMI = non-ST-segment elevation myocardial infarction.

#### Operative technic for CAD: bypass

Coronary artery bypass grafting (CABG)

 Aorto-coronary bypass (SVG)
 LIMA, RIMA, radial artery
 Continous stitches with
 7-0, or 8-0 non-adsorbable suture
 (Prolene)

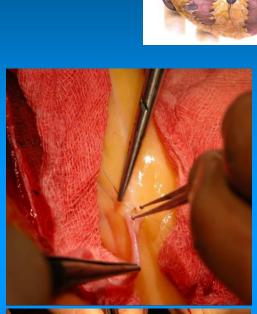



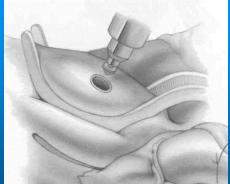

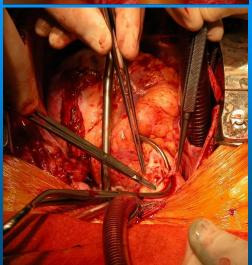

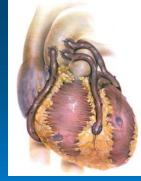

#### Acute coronary operation

High mortality (5-15%)
-no time for correct preparation (foci, carotid Doppler),
-bleeding (ASA, clopidogrel, etc.),
-AMI is going on

**Primarily PCI recommended** – opening the culprit lesion

Mechanical complication  $\rightarrow$  urgent operation

Not suitable for PCI  $\rightarrow$  acute CABG

If possible, delayed acute operation after discontinuing anti-TCT drugs (3-7 days), until then observation, LMWH, nitrate

#### **Treatment of acute mechanical complications of AMI**

- Free wall rupture (tamponade, cardiogenic shock)
- Ventricular septal rupture (pulmonary edema, cardiogenic shock)
- Papillary muscle rupture, chorda rupture (acute MR, pulmonary edema, cardiogenic shock)

Life-threatening conditions

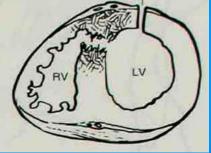

(~100% mortality), urgent operation is life saving ! Circulatory support (inotropes, IABP in acute MR)

<u>Operation:</u> correcting the mechanical complication + CABG

## Possible Grafts for CABG

- Great saphenous vein (SVG)
- Internal thoracic artery pedicle (LIMA, RIMA)
- Radial artery free graft (RA)
- Gastroepiploic artery
- Teflon conduit (bad results)

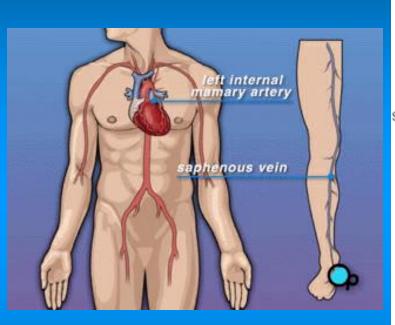

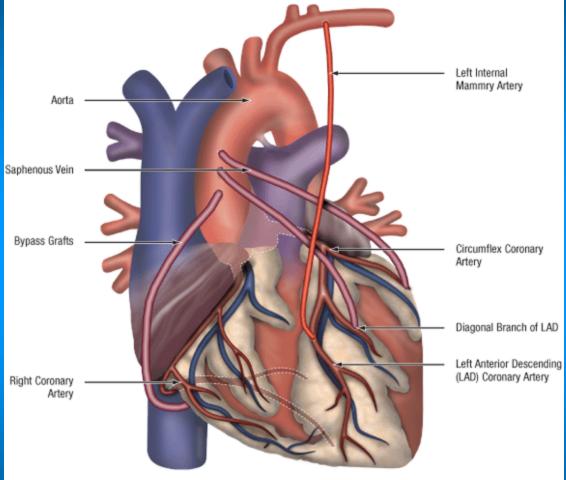

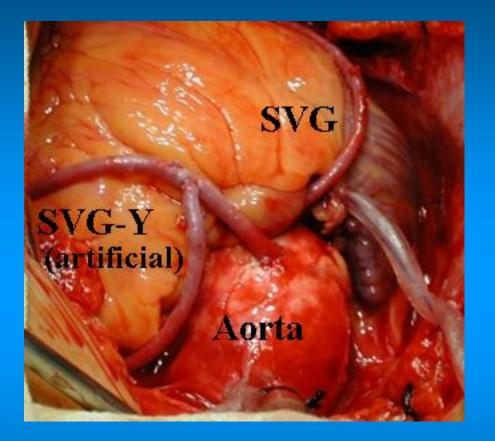

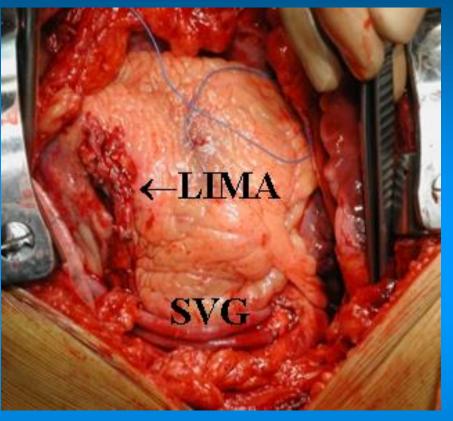

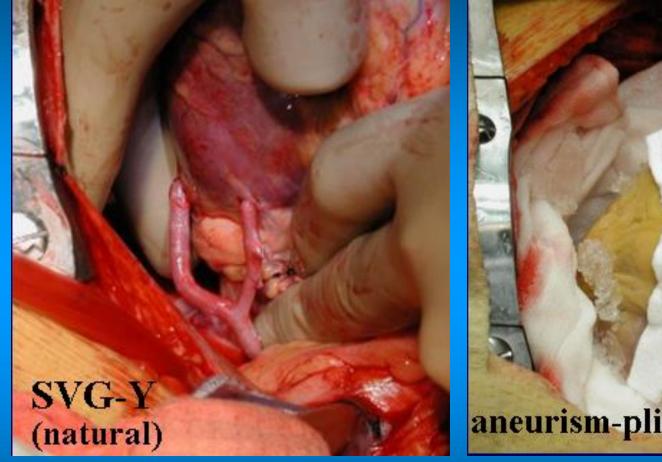

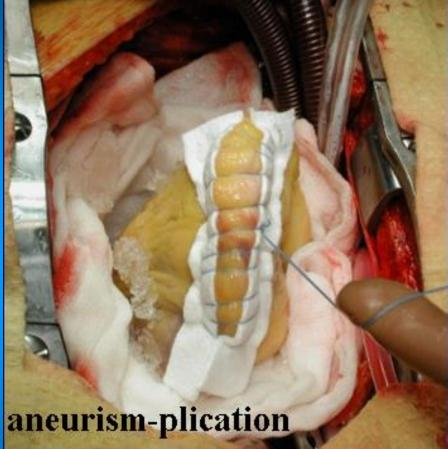

## Results of CABG

- Operative mortality below 5 %
- Significant improvement of surviving and qualtity of life
- 90% patency rate at 10 years for arterial grafts
- 80% patency rate at 1 year and 60-70% at 5 years for venous conduits

#### Table 11. Technical Recommendations for Coronary Artery Bypass Grafting

	Recommendation	Level of
	Recommendation	Evidence
Procedures should be performed in hospital structure and by team specialized in cardiac surgery, using written protocols	Class I	В
Arterial grafting to LAD system is indicated	Class I	A
Complete revascularization with arterial grafting to non-LAD coronary system is indicated in patients with reasonable life expectancy	Class I	A
Minimization of aortic manipulation is recommended	Class I	С
Graft evaluation is recommended before departure from operating theater	Class I	С
LAD = left anterior descending (artery).		

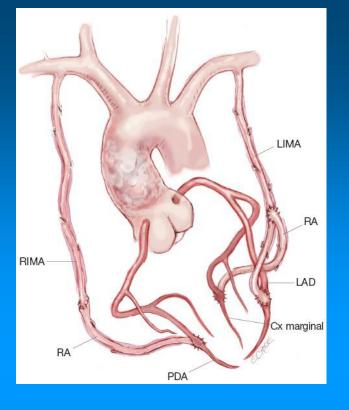

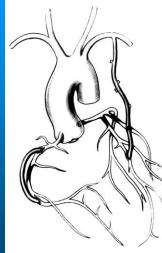

The gold standard for CABG is the left internal mammary artery (LIMA) to the left anterior descending artery (LAD), as this conduit selection provides increased survival and freedom from myocardial infarction, symptoms, and reinterventions compared to a saphenous vein graft (SVG) to the same artery. The proposed mechanism for this increased patency and subsequent improved clinical outcome is due to the inherent characteristics of the internal mammary artery endothelium and improved run-off of the LAD territory

> The concept of Total arterial revascularization: CABG with LIMA, radial artery, or both LIMA and RIMA

- No any aortic manipulation (side-clamping of aorta for central anastomosis), No SVG

## Cardiac CT images after CABG

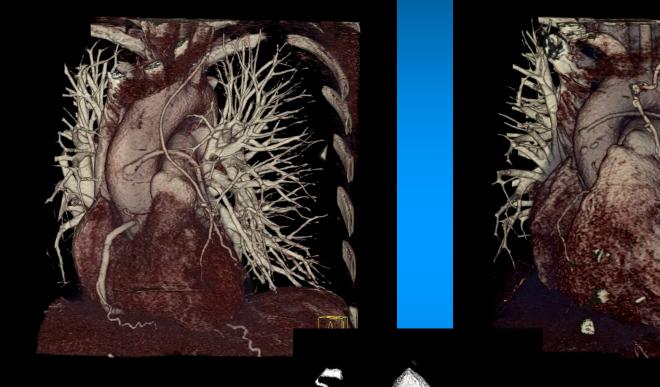

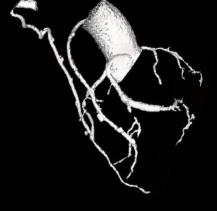

## **Complications after CABG**

- Perioperative infarction (unsatisfactory protection of the heart, injury of coronary arteries, competition of flow)
- Bleeding (heparinisation)
- Postoperative atrial fibrillation
- Pericardial, pleural fluid accumulation (tamponade)
- Hypoperfusion of the brain, kidney, ect.
- Occlusion or stenosis of grafts
- Mediastinitis
- Death

#### Types of CABG operations

 Coronary bypass surgery on cardiopulmonary bypass (CPB) - extracorporeal circulation (ECC), heart-lung machine, On-Pump operation

2. Minimally invasive coronary artery bypass surgery

- minimally invasive direct coronary artery bypass (MIDCAB),
- off-pump coronary artery bypass (OPCAB),
- totally endoscopic, robot-assisted coronary artery bypass grafting (TECAB)

## OnPump operations (ECC, CPB)

#### The heart-lung machine (ECC, CPB)

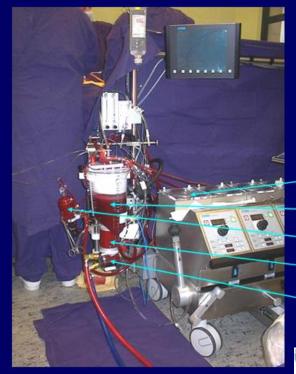



roller pump (2)
rezervoir (1)
bubble trap (5)
oxygenator (3)
heat exchanger (4)

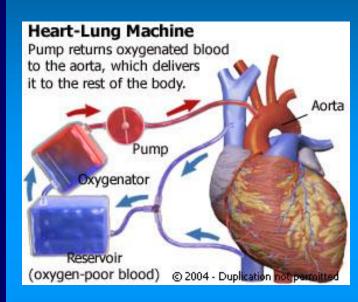

# OnPump operation (CPB)

- Bloodless area with excluding the heart and lungs
- Stable (motionless) operative area
- Stroke volume is independent of manipulations
- Possibility of opening the heart chambers
- Easy access for any coronary artery (bloodless, empty heart)

- Several possible complications of ECC (arteficial surface of the tube system and oxygenator) and cross-clamping of the aorta:
  - Haemolysis, anaemia
  - Systemic inflammatory response
  - Transient immunodeficiency
  - Haemostasis disturbances, DIC
  - Embolization (air, plaque, plastics)
  - Locoregional hypoperfusion (kidney, brain)

# Off-pump operations (OPCAB)

- Avoiding of complications of ECC
- Less operative stress for the patients
- Less manipulations on the aorta
- Need for special stabilizer
- Occluder or shunt occluder
- Difficult access for posterior arteries
- Can not be opened a heart chamber
- Operative manipulation influences the stroke volume



 There are no significant differences between OPCAB and OnCAB operations's early and late results

## Off-pump technic

- Half dose of Heparine
- Deep stitch into the pericardium (positioning)
- Stabilizer (Octopus vacuum)
- Stitches under the coronary arteries (bleeding)
- Intra-coronary or aorto-coronary shunt (ischemia)
- First anastomosis: LIMA-LAD, or occluded coronary artery

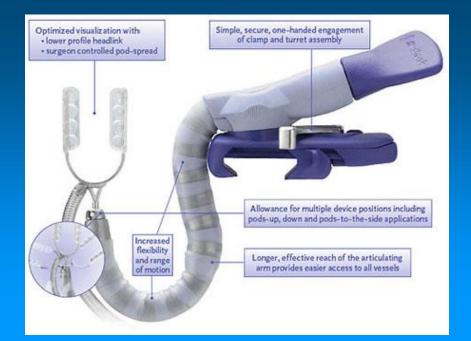

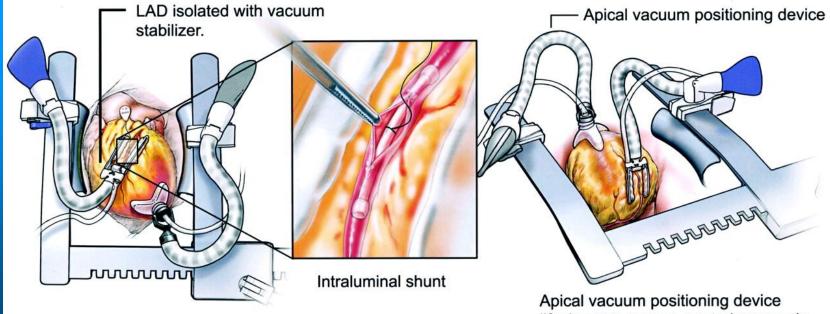

lifts heart to access posterior vessels

# MIDCAB (minimally invasive direct coronary artery bypass)

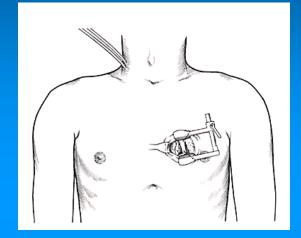

 Usually: thoracoscopically harvested LIMA to LAD anastomosis

Direct coronary anastomosis performed through a 6-cm anterior minithoracotomy

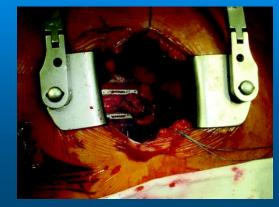

Traditional heart bypass incision

Minimally invasive heart bypass incision

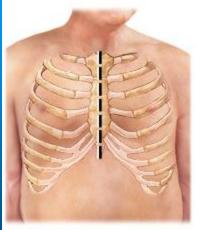

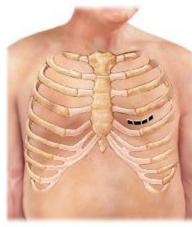

# Robotic totally endoscopic coronary artery bypass (TECAB)

- TECAB is a minimally invasive endoscopic surgical approach using the *daVinci robotic telemanipulation system* to perform CABG on the arrested or beating heart.
- The complete surgical procedure is performed through port incisions (3-4, 1cm long) using robotic telemanipulation. Robotic CABG is technically demanding and requires completion of a learning curve.
- The main advantages of robotic TECAB are a significant *reduction* of surgical trauma and preservation of thoracic integrity and earlier return to normal activities.

 1998: Loulmet et al. in Paris performed the first-in-man robotic TECAB in 2 men using the first-generation da Vinci robotic system on arrested heart (LIMA-LAD anastomosis)

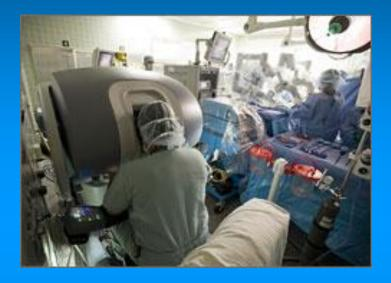

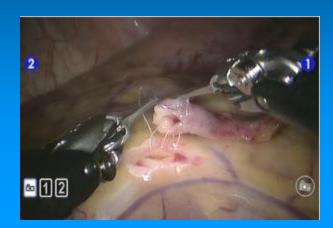

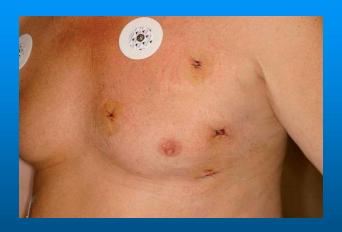

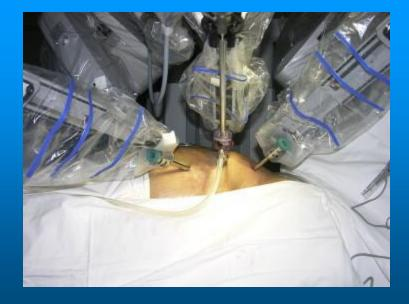

#### Hybrid Revascularization

For patients with complex lesion another newly emerging *alternative* is hybrid revascularization. Under this paradigm, **both percutaneous coronary** intervention and minimally invasive CABG surgery are performed during the same procedure. Typically, the LIMA is anastomosed to the LAD, whereas the right and circumflex systems are stented.

(MIDCAB / TECAB LIMA-LAD + CxOM and RCA stent implantation)

## **Follow-up for CABG**

Before discharge screening for ASA efficiency by thrombocyte aggregometry (TAG), adding clopidogrel if necessary, LMWH

Cardiac surgery control at 6-8 weeks: complaints, wound heeling, sternum stability, ECG, Echocardiography

Cardiology control every 6 months or annually (ECG, stress test, Echocardiography), on demand interventional or cardiac surgical control, see family physician

Anti-platelet drugs life-long, if should be stopped before any intervention  $\rightarrow$  administer LMWH

Secondary prevention: lifestyle, diet, drugs (statin, anti-TCT,  $\beta$ -blocker, etc.)

# What is the future?

- Stent implantation?
- CABG, MIDCAB,
- TECAB
- Hybrid operation
- Drugs? Prevention
- Gene therapy, stem cell therapy
- Arteficial grafts? Tissue engineering?

# Valve surgery

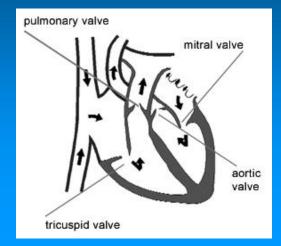

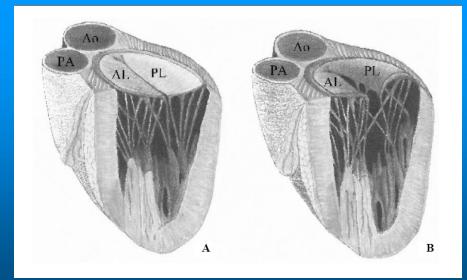

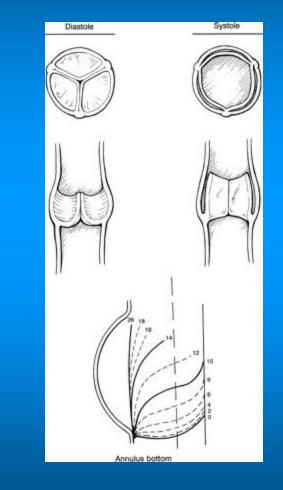

### Brief history of valve surgery

- 1923: Cutler: cut the stenotic MV through the apex with a special curved knife
- 1925: Souttar: Closed mitral commissurotomy. Digitally opened the MV through the appendage of the LA
- Tubb's dilator
- 1955: open technics on CPB
- **Repair** of the MV (Carpentier, Reed)
- 1961: mechanical prosthesis (Starr and Edwards)
- Bioprosthesis
- Repair (preserve the native valve)
- Transcatheter aortic valve impl. TAVI, Mitra-Clip

## Valvular heart diseases

- Stenotic valve disease
- Regurgitation (insufficiency)
- Combined valve diseases
- Multiple valvular disease
- Acute / chronic

## Acute valve disease

- Chordal tearing (mitral)
- Perforation (endocarditis)
- Rupture of aortic valve cusp (acute aortic dissection)
- Acute thrombosis of an arteficial valve
- Papillary muscle rupture (complication of AMI)

Diagnosis is based on Echocardiography

- Diameter and volume of the chambers
- Wall thickness and wall motion, ejection fraction
- Valves: calcification, adhesion, constriction, scarring, thinning or thickening, disruption of chordae, abnormal motion of the leaflets (prolapse), area (cm<sup>2</sup>)
- Doppler: direction and speed of flow, abnormal flow



#### Arteficial valves

biograft

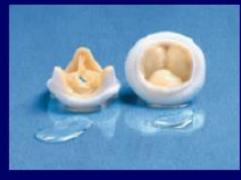





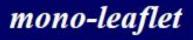









#### Calcified, stenotic aortic valves in situ

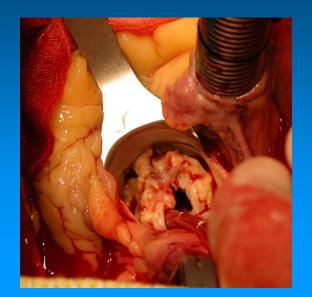

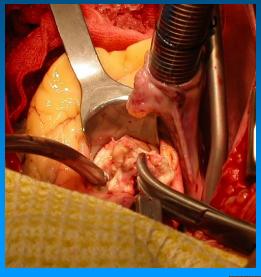

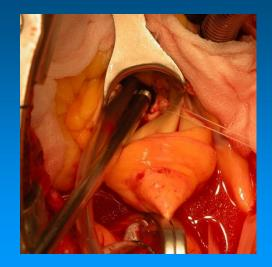

#### Excised degenerated cusps

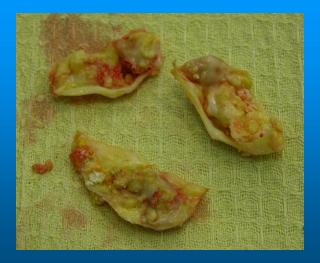

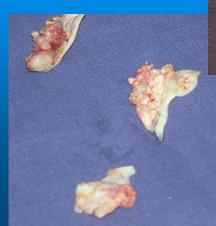



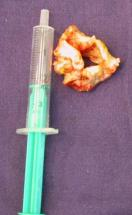

## Technic of valve replacement

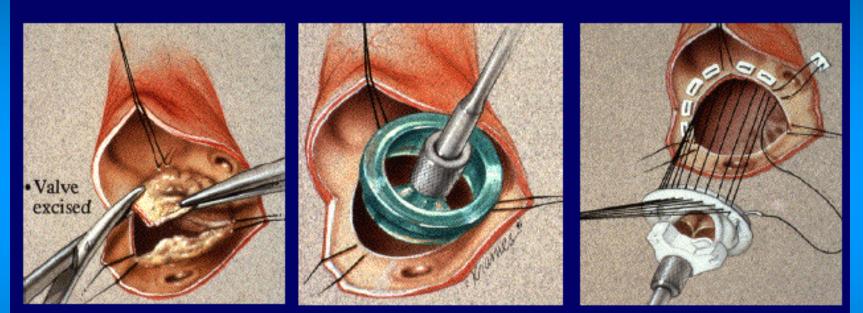

Excision of the diseased valve

Measuring the annulus

Suturing the valve with teflonpledgeted stitches

### Aortic valve replacement

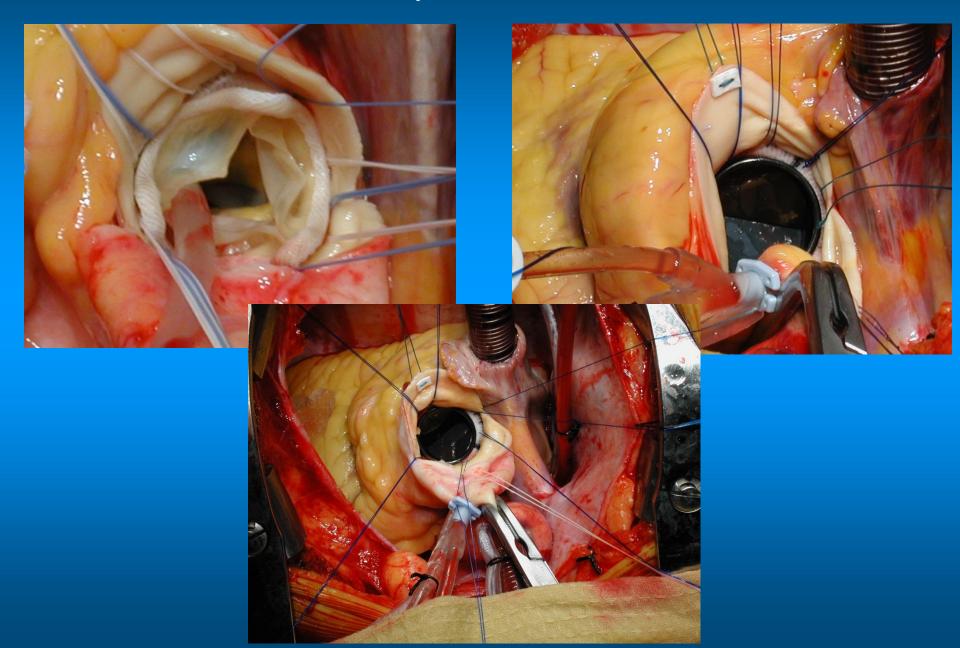

# **Diseases of the aortic valve**

Stenosis:		
Grade	Orifice area	
Normal	<b>3.0-4.0 cm<sup>2</sup></b>	
Mild	$1.5 - 3.0 \text{ cm}^2$	
Medium	$1.0 - 1.5 \text{ cm}^2$	
Serious	<1.0 cm <sup>2</sup>	

Average transvalvular pressure gradient >50Hgmm

*Regurgitation:* Grade I-IV (size of jet)

#### **Indications for op.:**

- complaints
- signs of heart failure
- significant stenosis and/or regurgitation
- decreasing EF
- progressive LV dilation

## **Bentall operation**

#### Billentyűs érprotézis



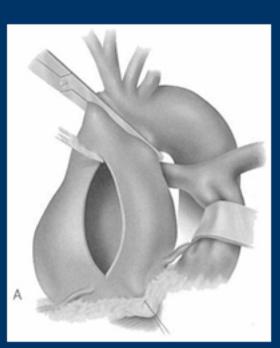

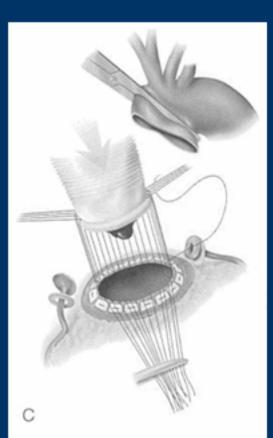

#### Billentyűs érprotézis felvarrt coronariákkal in situ

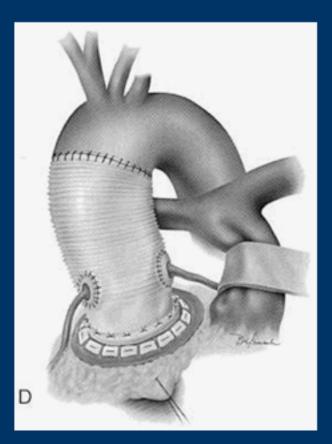

## **Diseases of the mitral valve**

Stenosis:

Average transvalvular pressure gradient >10Hgmm Area<1.5cm<sup>2</sup> (n: 4.0-5.0 cm<sup>2</sup>)

**Regurgitation:** Grade I-IV (size of jet)

#### **Indications for op.:**

- complaints
- signs of heart failure
- significant stenosis and/or regurgitation
- decreasing EF
- progressive LV dilatation
- pulmonary hypertension? (systolic > 60Hgmm)

#### **CABG can improve mild or moderate MR**

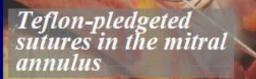

Mechanical valve in the mitral position

#### Mitral valve implantation

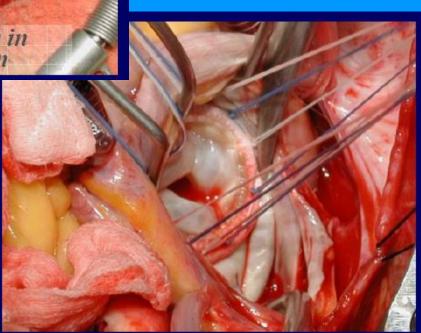

**Biograft in mitral position** 

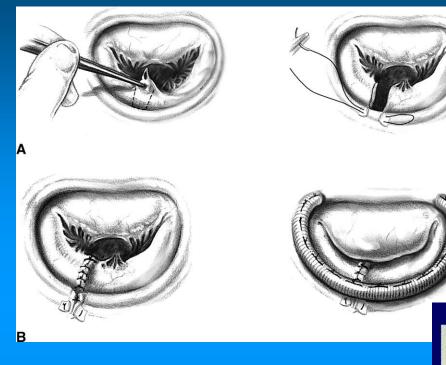

#### **Repair of the mitral valve**

Quadrangular resection with annuloplasty ring

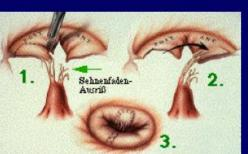

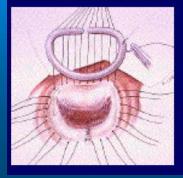

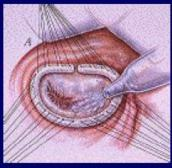

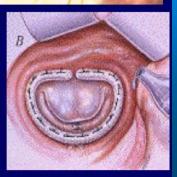

 Valve Implantation— teflon pledgeted U-stitches, or continuous stitches

- Mechanical valve
- Biological valve

2. Valvuloplasty (repair of the own valve):

annuloplasty: tightening the annulus by a *ring* (Carpentier) or a double C-shaped annular suture (DeVega),

comissurotomy, excision of the part of leaflet with ruptured chordae, decalcification, arteficial chorda implantation

 Benefit: The own value is the best value: better flow-characteristics, only transient anticoagulation is needed

-Disadvantage: result dependent on the surgeon's experience, possibility of recurrence

## Valve surgery

Mechanical valve:

pyrolit carbon surface- hard, durable, antithrombogenic but *anticoagulation for lifetime*: cumarine or warfarin every day Contraindication: serious gastric ulcus, pregnancy, hematol. disease The most important: PTR – INR level control in every month!!!

Biological valve:

anticoagulation only for 3 months the lifetime of the valve is about 8-12 years porcine, bovine (xenograft) stentless (without sewing ring) homograft autograft (own pulmonary valve- Ross op.)

# **Diseases of the tricuspid valve**

regurgitation: generally concomitant to mitral insuff., a result of annulus-dilation in CAD IV. drug abusers: right sided endocarditis

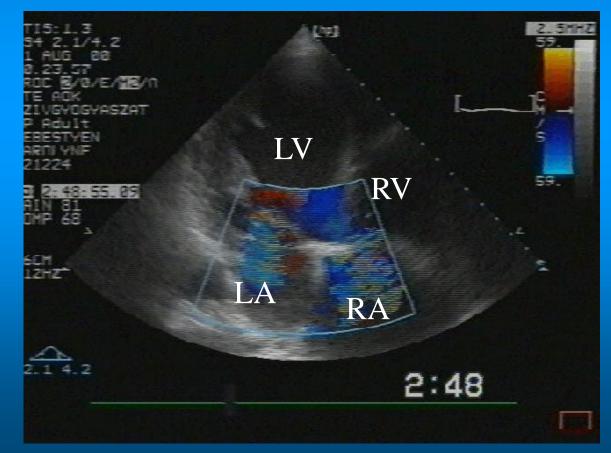

## DeVega plasty in tricuspidal position

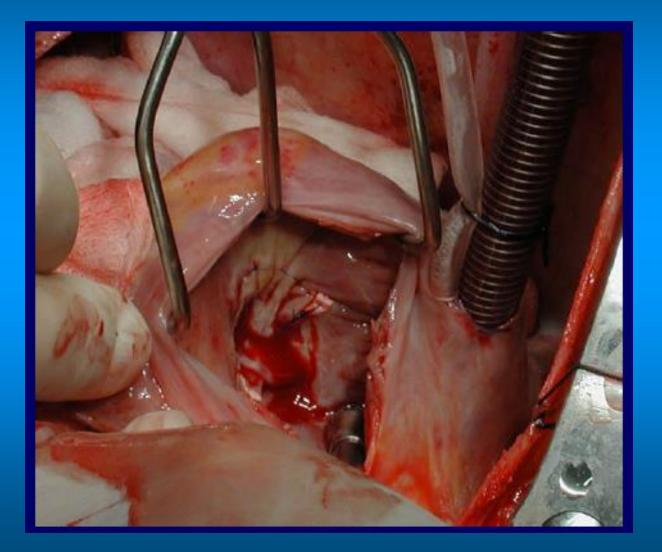

## Complications after valve surgery

- Arrhytmias, atrial fibrillation
- Pericardial fluid accumulation, tamponad,
- Bleeding
- Wound healing infection, mediastinitis
- Neurological anomalies- due to embolisation, hypoperfusion
- Perioperative infarction, heart failure
- Late complications:
  - Thromboembolic complications, valve thrombosis
  - Bleeding complications (brain, joint, gastric bleeding overdose of cumarin)
  - paravalvular leak (anaemia)
  - Endocarditis of the implanted valve
  - Degeneration of biological valve need of reoperation

## Minimally invasive valve implantation TAVI procedure (Trans Aortic/Apical Valve Impl.)

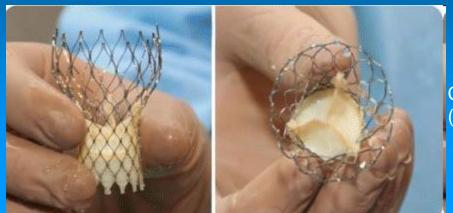

Corevalve (Medtronic)

#### For "High Risk" patients over 70y

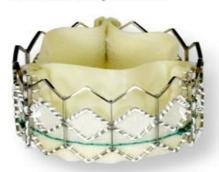

Edwards Sapien THV

 Tri-leaflet bovine pericardial tissue treated with ThermaFix Process



 Balloon expandable stainless steel stent for sutureless implantation

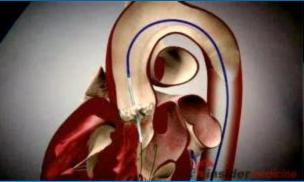

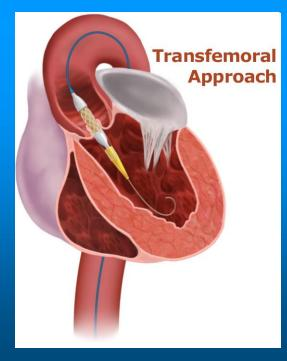

## **Results of Meta-analysis**

	<b>TAVI,</b> 1688 patients	AVR, 1777 patients
Mortality	7.5%	6.9%
Cardiovasc. mortality	3.7% (12.8%)	3.6% (11.9%)
Stroke	2.6% (4.5%)	2.3% (3.4%)
Stroke/TIA	4.6%	3.9%
Vascular complications	13.8%	2% *
Major bleeding	9.7%	20.5% *
AMI	0.5%	0.5%
Acute kidney insufficiency	6.5%	5.3%
Postop. PM impl.	13.2%	3% *
Postop. aortic regurgitation	7.8%	0.6% *

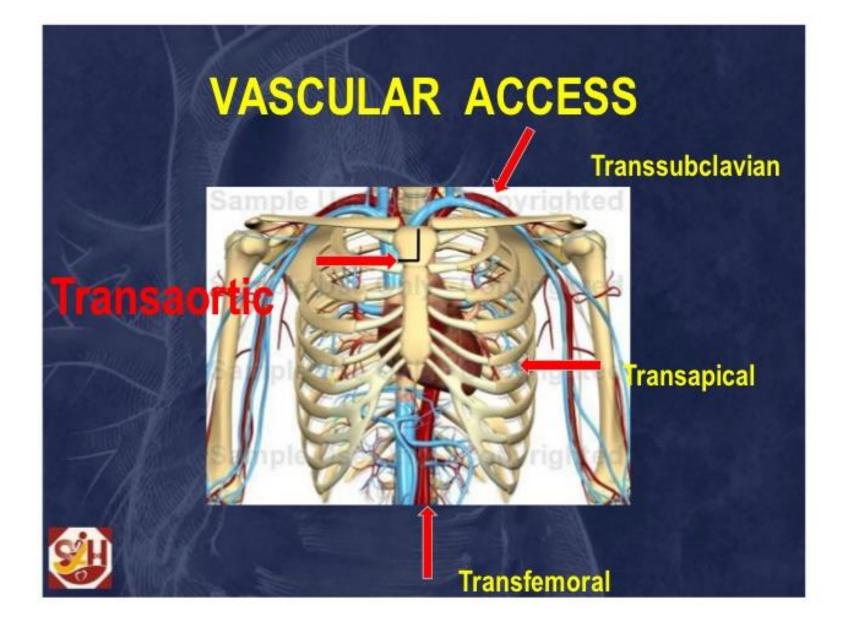

# **Trans-apical TAVI**

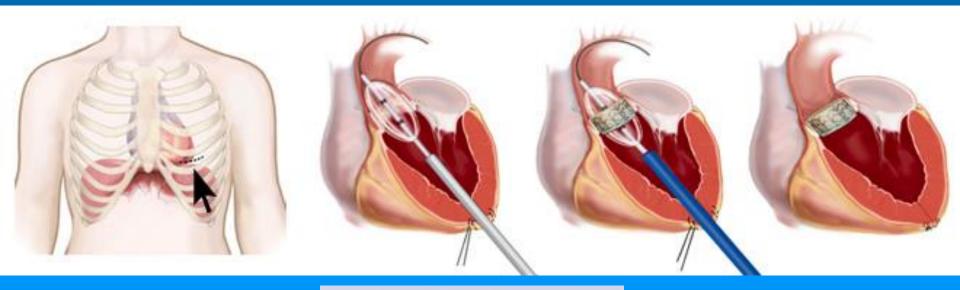

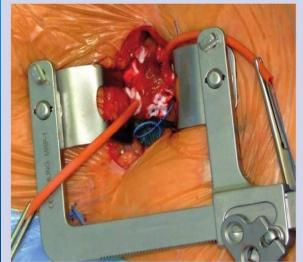

# Minimally invasive – catheter based mitral valve repair (MitraClip)

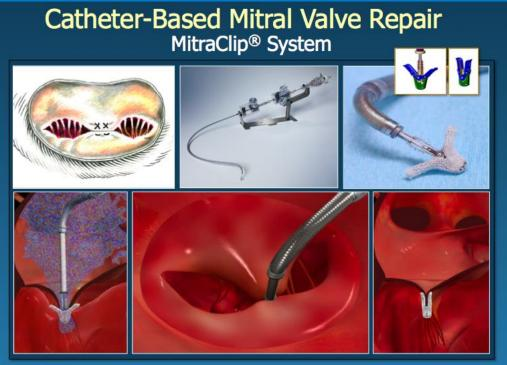

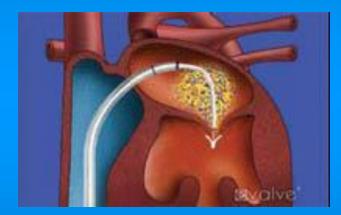

\*NorthShore Evanston Hospital

## Patient follow-up after valve op.

Anticoagulation: Syncumar/Cumadine to INR Biograft: 3-6 months (INR 2.0-3.0), now ASA+clopi Mechanical: life-long (*Ao: 2.0-3.0, M: 2.5-3.5*) Tell it before any medical intervention ! 1 week before any operation change to LMWH postoperatively heparine for some days

**Endocarditis profilaxis:** antibiotics In case of dental extraction (depuration) or before and after any invasive intervention amoxicillin+clavulanic acid, erythromycin

## Apico-aortic conduit valve

#### Valve



#### LV connector



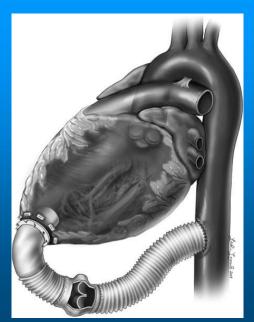

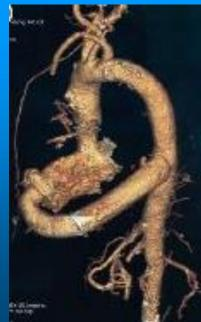

Graft

